

Stage Two

Overarching case scenario 24

AGE AND GENDER 35 years, Female

ETHNIC BACKGROUND Caucasian

OCCUPATION AND HOBBIES. Human Resources Director. Hobbies: Nightclubbing

PRESENTING SYMPTOMS AND HISTORY Four days ago right eye became uncomfortable. It was also red and 'angry' looking. Went to GP and was diagnosed as having an eye inflammation and given drops (chloramphenicol). The right eye has since become painful and vision has gone a little misty. Left eye good vision. Worried that symptoms haven't subsided, so came in for eye examination. No previous history of eye problems and does not wear spectacles (not had eye test for 10 years). Mother suffers from glaucoma.

GENERAL HEALTH AND MEDICATION Oral contraceptive

PRESENT Rx, CENTRATION AND ACUITIES: No spectacles worn

PD/NCD 62/58 mm

VISION R 6/12 N8 L 6/4 N5

PINHOLE VISION R 6/12- L 6/4

REFRACTION

R +0.25 DS

L +0.25 DS

VA

Distance R 6/12 L 6/4

Near R N8 L N5

ACCOMMODATION R 9.00 D L 9.00 D

BINOCULAR STATUS with and without Rx D NMD N 4 XOP

MOTILITY Full with no diplopia

CONVERGENCE 10cm

PUPIL REACTIONS D, C and N full but slow R & L. No RAPD

FUNDUS EXAMINATION: see attached

FIELDS Patient too uncomfortable for reliable results

IOP R 20mmHg L 20mmHg @ 3.30pm Perkins

EXTERNAL EYE EXAMINATION: see attached

Fundus Image

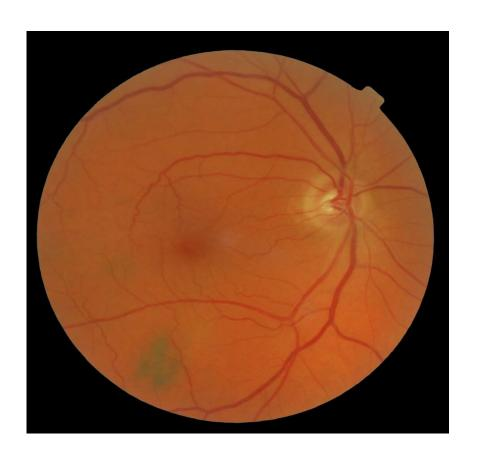

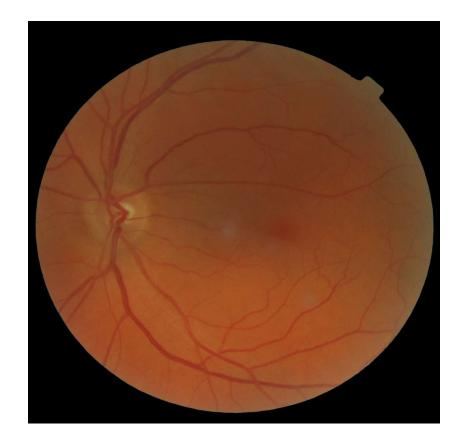

External Eye RE

(cornea on left, Iris/lens on right)

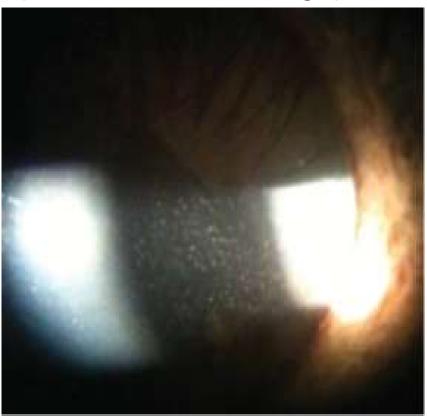

(cornea on left, lens on right)

